International Journal of Current Advanced Research

ISSN: O: 2319-6475, ISSN: P: 2319-6505, Impact Factor: 6.614

Available Online at www.journalijcar.org

Volume 7; Issue 3(G); March 2018; Page No. 10878-10880

DOI: http://dx.doi.org/10.24327/ijcar.2018.10880.1867



PREVALENCE OF BENIGN MIGRATORY GLOSSITIS AND ANGULAR CHEILITIS IN A SAMPLE OF THE CELIAC POPULATION

Antonia Sinesi¹., Savino Cefola²., Luca Viganò³ and Cinzia Casu⁴

¹Antonia Sinesi, RDH, Freelancer, Canosa di Puglia, Italy ²Savino Cefola, DDS, Private Dental Practice, Barletta, Canosa di Puglia, Italy ³Luca Viganò, DDS, University of Milan, Department of Radiology, Milano, Italy ⁴Cinzia Casu, DDS, Private Dental Practice, Cagliari, Italy

ARTICLE INFO

Article History:

Received 16th December, 2017 Received in revised form 20th January, 2018 Accepted 4th February, 2018 Published online 28th March, 2018

Key words:

Migrant Glossitis, Angular Cheilitis, Celiac Desease

ABSTRACT

Introduction: Benign Migratory Glossitis (BMG) is characterised by irregular areas of loss of filiform papillae, surrounded by white margins. Angular chelitis is a lesion that affect the angle of the mouth where both skin and mucosa may be involved and is characterized by maceration, erythema, and crust formation. Celiac disease (CD), is a condition in which genetically predisposed individuals exhibit damages in the small intestine villi as a consequence of an abnormal immune response subsequent to the ingestion of gluten. The aim of this study is evaluate the prevalence of BMG e Angular Cheilitis in a infant celiac population of 212 patients.

Materials and Methods: 212 patients, aged between 6 and 12 years old, were included in this study. Patients were examined every 4 months for a period of 2 years. Patients who developed at least once case of migrating glossitis and / or angular cheilitis were recorded. **Results:** 19 patients (9%) were affected by benign migrant glossitis, 6 patients (3%) were affected by angular cheilitis.

Discussion: Our results are in agreement with those of a previuos study. The relationships between these 2 oral conditions and celiac disease should be investigated to find out the causes and to find an appropriate therapy.

Copyright©2018 Antonia Sinesi et al. This is an open access article distributed under the Creative Commons Attribution License, which permits unrestricted use, distribution, and reproduction in any medium, provided the original work is properly cited.

INTRODUCTION

Benign Migratory Glossitis (BMG) is characterised by irregular areas of loss of filiform papillae, surrounded by white margins. The most important characteristic of this condition is that these areas vary widely in appearance, size, number, location, due to the healing of one edge and proliferation of another. They frequently disappear, then they recur and coalesce in variable proportions, so that the lesions appear to migrate (1). The increased prevalence of BMG among psoriatic patients and similar microscopic characteristics, support the idea that PS and BMG are associated conditions (1).

Psoriasis is clinically classified into two main groups: pustular and non-pustular lesions (2). The most common manifestations of the disease is a chronic desquamative plaque which involves the extensor surface of elbows, knees, and scalp. Additionally, nail involvement is usually seen and psoriatic arthritis occurs in some patients (2).

*Corresponding author: Antonia Sinesi Antonia Sinesi, RDH, Freelancer, Canosa di Puglia, Italy In a Brazilian recent epidemiological study, the prevalence of BMG is 7%, in a observed population of 6000 patients. 54% of the patients with BMG was woman, 86% was Caucasian with average age of 30.3 years, ranging from 1 to 90 years old (1). In a Iranian study, prevalence of oral lesion in psoriatic patients, such as fissured tongue and BMG is 46,9% (2).

Angular chelitis is a clinical diagnosis of the lesion affecting the angle of the mouth where both skin and mucosa may be affected and is characterized by maceration, erythema, and crust formation (3). Microorganisms isolated from the angular cheilitis are Candida particularly, *Candida albicans*, *Staphylococcus aureus* and β -haemolytic streptococci (3). There are no recent data on the prevalence of this desease in the literature.

Celiac disease (CD), also known as "Coeliac sprue", is an autoimmune disease in which genetically predisposed individuals exhibit damages in the small intestine villi as a consequence of an abnormal immune response subsequent to the ingestion of gluten (4). The diagnosis of CD is made from the clinical and histological findings, which also allows to classify this disease into four main types; classical, atypical, silent and latent (4).

In the study of Bramanti *et al.* (5) the geographic tongue was found in 5/50 (10%) ascertained coeliac patients, 4/21 (19%) potential coeliac patients, and 2/54 (3.7%) control subjects. Cigic *et al.* found that 9 (15%) patients with geographic tongue were positive for IgA tTG and in those patients histological changes consistent with CD were confirmed by duodenal biopsy (6).

The aim of this study is evaluate the prevalence of BMG e Angular Cheilitis in a infant celiac population of 212 patients.

MATERIALS AND METHODS

212 patients were enrolled in this epidemiological study. Only subjects with histological diagnosis of celiac disease aged between 6 and 12 years old, were included in this study. Patients come from a geographical area of southern Italy and have been visited by a dentist and a dental hygienist. Patients were examined with a objective examen every 4 months for a period of 2 years. Patients who developed at least once case of migrating glossitis and / or angular cheilitis were recorded.

RESULTS

123 were male patient (58%), 89 were female patients (42%, fig 1). 187 out of 212 patients had not developed any case of benign migrating glossitis, or angular cheilitis, over the 2 years of observation. 19 patients (9%) were affected by benign migrant glossitis, 6 patients (3%) were affected by angular cheilitis (fig 2).

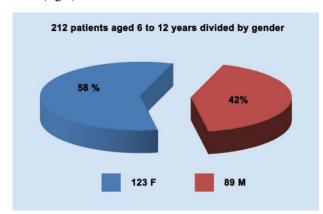

Fig 1 212 patients aged 6 to 12 years old divided by gender.

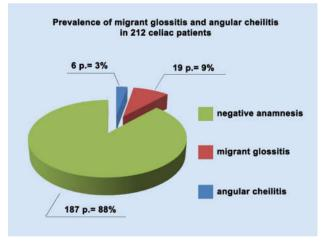

Fig 2 Prevalence of migrant glossits and angular cheilitis in celiac

DISCUSSION AND CONCLUSION

Several studies have analyzed the correlation between oral lesions and the presence of celiac disease. Some authors have studied the prevalence of aphthous lesions. Saraceno *et al.* found that RAS appear in 69% of the CD patients, compared to the 43% in the control group (7). In a work of Campisi *et al.* the prevalence of oral soft tissues lesions was 42% in the coeliac disease patients and 2% in controls (8).

Some authors investigated the linkage between enamel erosion and celiac desease. In a recent study of Cantenkin K *et al.* researchers concluded that the prevalence of enamel defects and recurrent apthous stomatitis (RAS) was greater in celiac patients than in the control group. Enamel defects (in at least one permanent tooth) were observed in 12 out of 25 (48%) children in the CD group and four out of 25 children (16%) (9). Also Procaccini *et al.* have studied this phenomenon (10). An association between Oral Lichen Planus (OLP) and CD was found. The authors of a recent study confirmed the increased frequency of CD among OLP patients. Also they concluded that CD screening should be considered in OLP patients, since untreated CD can present many complications and reduce a patient's quality of life (11).

Very few studies are conducted on the prevalence of BMG and angular cheilitis in CD patients (5,6). Previous works had underlined the association between CD and other oral immune disorders. BMG had an uncertain etiopathology but is strictly connected with immune disorders (1). Our results are in agreement with those of Bramanti *et al.* (5). Angular cheilitis may appear in various forms; sometimes limited to the corner of the mouth, sometimes also the adjacent skin could be involved. It can also appear as a bilateral or monolateral lesion (3). Angular chielitis is an infection desease. *S. Aureus* were found in 75.7% of angular cheilitis, *Candida* in 48.4%, and streptococci in 13% of the cases (3). Physical debility induced by cronic and immune inflammatory diseases often causes persistent infections.

The relationships between these 2 oral conditions and celiac disease should be investigated to find out the causes and to find an appropriate therapy and a protocol of prevention of the same

References

- Talee R, Hajheydari Z, Moghaddam AY, Moraveji SA, Ravandi BF. Prevalence of Oral Mucosal Lesions and Their Association with Severity of Psoriasis among Psoriatic Patients Referred To Dermatology Clinic: A Cross-Sectional Study in Kashan/Iran. Open Accesed Maced J Med Sci. 2017 Oct 24; 5(7):978-982.
- Jorge MA, Gonzaga HFS, Tomimori J. Picciani BLS, Barbosa CA. Prevalence and heritability of psoriasis and benign migratory glossitis in one Brazilian population. *An Bras Dermatol*. 2017 Nov-Dec; 92(6):816-819.
- 3. Oza N, Doshi JJ. Angular cheilitis: A clinical and microbial study. *Indian J Dent Res* 2017; 28:661-5.
- 4. Martin Jajam, Patricia Bozzolo, Sven Niklander .Oral manifestations of gastrointestinal disorders. *J Clin Exp Dent.* 2017; 9(10):e1242-8.
- Bramanti E, Cicciu M, Matacena G, Costa S, Magazzu G. Clinical evaluation of specific oral manifestations in pediatric patients with ascertained vs potential coeliac

- disease: A Cross-Sectional Study. Gastroent Res Pract 2014.
- Cigic L, Galic T, Kero D, et al. The prevalence of celiac disease in patients with geographic tongue. J Oral Pathol Med 2016; 45(10): 791-6.
- Saraceno R, Perugia C, Ventura A, LORè B, Chimenti S, Docimo R. G Aphthous, celiac disease and other dental disorders in childhood. *Ital Dermatol Venereol*. 2016 Jun;151(3):239-43Epub 2015 Apr 9.
- 8. Campisi G., Di Liberto C., Iacono G., Compilato D., L. Di Prima L., *et al.* Oral pathology inuntreated coelic disease. *Aliment Pharmacol Ther* 26, 1529-1536.
- Kenan Cantekin, Duran Arslan, Ebru Delikan. Presence and distribution of dental enamel defects, recurrent aphthous lesions and dental caries in children with celiac disease. *Pak J Med Sci* 2015 Vol. 31.
- 10. Maurizio Procaccini, Giuseppina Campisi, Pantaleo Bufo, Domenico Compilato, Claudia Massaccesi, Carlo Catassi, Lorenzo Lo Muzio. Lack of association between celiac disease and dental enamel hypoplasia in a case-control study from an Italian central region. *Head* & FaceMedicine 2007, 3:25
- Cigic L, Gavic L, Simunic M, Ardalic Z, Biocina-Lukenda D. Increased prevalence of celiac disease in patients with oral lichen planus. *Clin Oral Investig*. 2015 Apr; 19(3):627-35.

How to cite this article:

Antonia Sinesi *et al* (2018) 'Prevalence of Benign Migratory Glossitis And Angular Cheilitis in A Sample of the Celiac Population', *International Journal of Current Advanced Research*, 07(3), pp. 10878-10880. DOI: http://dx.doi.org/10.24327/ijcar.2018.10880.1867
