International Journal of Current Advanced Research

ISSN: O: 2319-6475, ISSN: P: 2319-6505, Impact Factor: 6.614 Available Online at www.journalijcar.org Volume 9; Issue 12 (C); December 2020; Page No.23530-23532 DOI: http://dx.doi.org/10.24327/ijcar.2020.23532.4661



SURGICAL MANAGEMENT OF STAFNEY BONE DEFECT - A CASE REPORT

Dwarkadas G Adwani, Milind Naphade, Anuradha Dalal, Nitin Adwani, Rajeshree Gondhalekar and Rajesh Gondhalekar

Oral and Maxillofacial Surgery Department, VYWS Dental College and Hospital, Amravati

ARTICLE INFO	ABSTRACT
Article History:	Stafne bone cavity is a rare mandibular defect with unknown etiology, often defined as
Received 10 th September, 2020	static lesions located in the angle of the mandible. It is characterized by a round or ovoid,
Received in revised form 2 nd	well-defined border, unilocular radiolucency. Controversy always remained amongst the
October, 2020	maxillofacial surgerons whther to go for surgical intervention or not. This article describes
Accepted 26 th November, 2020	the case of a 37-year-old patient, in whom a Stafne cyst showed a significant enlargement,
Published online 28 th December, 2020	reaching a size that necessitated surgical intervention because of the risk of pathological
	fracture. A literature search showed similar cases, where progression in the size of a stafne
Key words:	cyst could be radiographically documented. Consequently, the recommended management
	of these pseudocysts should be reconsidered.

Stafney bone defect, surgical intervention, mandible, pseudocyst

Copyright©2020 **Dwarkadas G Adwani et al.** This is an open access article distributed under the Creative Commons Attribution License, which permits unrestricted use, distribution, and reproduction in any medium, provided the original work is properly cited.

INTRODUCTION

Stafne bone cavity is a rare mandibular defect with unknown etiology. SBC was first described by Edward Stafne in 1942, who reported asymptomatic unilateral radiolucent defects in the posterior region of the mandible. The cavity appears as round or ovoid, well-demarcated, unilocular radiolucency were located between the mandibular angle and the third molar, below the inferior alveolar canal and above the mandibular base.¹⁸ These lesions are usually discovered by chance, mostly through conventional radiological examinations, and are often erroneously identified as traumatic lesions or mass lesions of the chin.¹⁹ Epidemiological data has shown an increased incidence of Stafne bone cyst in the middle aged males. The prevalence of Stafne bone cyst in published series has been reported to be from 0.10 to 0.48 % .^{6,12} However the incidence is much lower for bone cavity in the ramus of the mandible.

CASE REPORT

In 2017,a 37- year -old asymptomatic male was refered to VYWS Dental College And Hospital, Amravati in order to undergo routine panoramic radiograph. Radiological examination revealed a discrete round radiolucency at the angle of mandible. As these radiographic findings were consistent with a stafney bone defect, no operative treatment was conducted and the lesion was monitored. In, 2019 patient complained of pain, swelling, submandibular lymphadenopathy and trismus.

*Corresponding author: Dwarkadas G Adwani Oral and Maxillofacial Surgery Department, VYWS Dental College and Hospital, Amravati Patient also complained of difficulty in deglutition. Extraoral examination revealed hard submandibular gland on palpation with three clinically inflammed nodes which were soft mobile but tender. Intraoral examination revealed partially erupting 48 and badly carious 47. Then the patient was reffered to radiology department for routine OPG and routine biochemistry.

The OPG (fig 1) revealed single radiolucency in right mandibular body ramus region of size 3*3 cm approximately, 47 badly carious, 48 mesioangular impaction and also 38 impacted. Cone beam computerized tomography (CBCT) was found appropriate for further evaluation (Fig 3 and Fig 4). In 3D axiosaggital coronal section revealed a bony cavity medially below inferior canal and very tappering thin lateral cortical plate from right lower 46 to angle region. In axial section, examination uptohyoid bone revealed deep lobe of submandibular salivary gland with 3 subandibular nodes 1.3*2 cm approximately in size noticed. On soft tissue examination patient adviced to undergo FNAC to confirm diagnosis. FNAC revealed submandibularsailadinities. A diagnosis of idiopathic bone defect with deep lobe of infected submandibular salivary gland was made. Further evaluation with MRI was not considered necessary as the FNAC showed glandular tissue on HP examination.

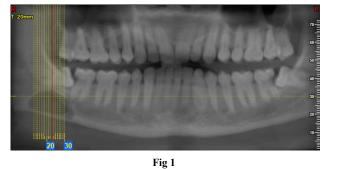

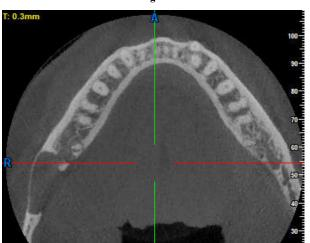

Fig 2

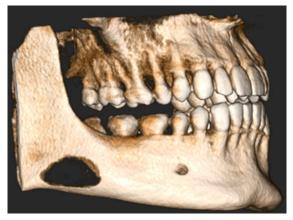

Fig 3

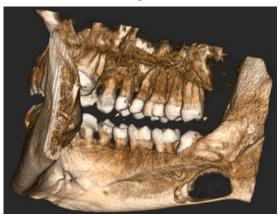

Fig 4

Patient improved with augmentin 1 gmBD, anti inflammatory and proton inhibitors. Patient was adviced surgical removal of third molar and root canal treatment with 47. He underwent the procedure and was kept under follow up. Post operatively during third week he still complained of pain and swelling in submandibular region. Inspite of the repeated counseling patient did not improve and we decided to undergo for surgical management.

In 2019, the area was operated on under general anaesthesia. An extraoral submandibular approach (Risdon) 2 finger below angle and lower border of mandible is taken to avoid injury to marginal mandibular branch of facial nerve. Dissection was carried out on subplatysmal plane, marginal mandibular branch of facial nerve was identified and it was retracted superiorly along with the facial vein, which was cut, ligated and reflected along deepcervical fascia. Anterior and posterior belly of diagastric was identified. The cystic lesion was identified at the angle of the mandible (fig 5). Macroscopically, no epithelial lining could be seen. A space-occupying lesion i.e submandibular gland was removed from the defect in the mandible. The excess tissue was removed and sent for histopathological examination. After this the bony cavity was irrigated, small bleeders were ligated, reconstruction plate (fig6) was fixed, 2 screws anterior and 3 screws posterior were placed. Haemostasis achieved and closure was done in layers, small corrugated drain was put. Patient tolerated the procedure well. Post operative healing was uneventful.

The histopathological examination showed normal salivary gland with ducts in the removed mass. There were no signs of inflammation. Therefore, the results were consistent with the diagnosis of a Stafne cavity.

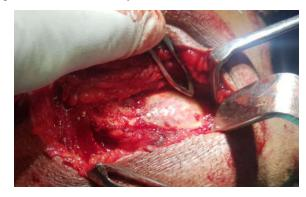

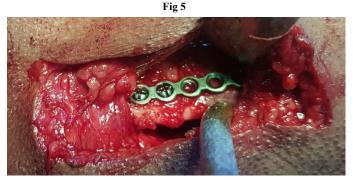

Fig 6

DISCUSSION

The pathogenesis of Stafney bone defect is not fully understood. Although most authors believe it has a congenital origin, others consider it as a developmental entity.¹⁷Stafne suggested that it could be related to a congenital defect due to entrapment of a glandular tissue portion during mandibular development.¹⁸ According to this, the submandibular salivary gland is responsible for development of posterior Stafeny bone defect, whereas entrapment of sublingual salivary gland causes anterior stafney bone defect.¹⁰

The following management for Stafne cavities is possible:

- 1. No surgical treatment; clinical and radiographical control examinations (3D CT and MRI for differential diagnostics) (Amaral and Jacobs, 1961)¹
- Surgical treatment and histological examination for diagnostic confirmation. (Richard and Ziskind, 1957)¹⁴
- 3. Indication for surgical treatment depending on the size and dynamics of the lesion.(H.Shibata *et al*, 1991)¹⁵

If the defect is identified as a Stafne cyst, a radiograph should be repeated after 12 months in order to enable an assessment of the dynamics of the process. If a growth in size of the defect or a change in the structure of the bone is identified, there is an indication for surgical intervention. In doing so a definite diagnosis, based on the histological examination, is possible. Further indication for surgical intervention is if the defect reaches a critical size for the stability of the mandible. (Christopher Prechtl *et al*, 2012)⁴

Enlargement of a Stafne cyst represents a rare clinical course of this pseudocyst. The diagnosis of the cause of an enlarging radiolucency at the angle of the mandible with loss of cortical plates cannot be made radiologically and requires histological examination to exclude malignant tumours, ameloblastomas, or squamous cell carcinoma arising in dentigerous cysts, necessitating surgical intervention. (Colbert *et al.*, 2012; Pirklbauer *et al.*, 2012)⁵.

CONCLUSION

In our opinion whenever cyst of such a large size is present, one should open and separate the content, do histopathology, agument mandible with bone graft and put osteosynthesis plate to strengthen the cortical bone for any future events.

References

- 1. Amaral WJ *et al.* (1961), Jacobs DS: Aberrant salivary gland defect in the mandible: report of a case. Oral Surg 14: 748e752, 1961.
- Arya S *et al.* (2019), Prevalence of Stafne's Cyst A retrospective analysis of 18,040 Orthopantomographs in Western India. *J Indian Acad Oral Med Radiol* 2019;31:40-4.
- 3. ChandramaniBhagwan More *et al.* (2015), Stafne's Bone Cavity: A Diagnostic Challenge. © 2015 Journal of Clinical and Diagnostic Research.
- 4. Christopher Prechtl *et al.* (2013), Enlargement of a Stafne cyst as an indication for surgical treatment e A casereport., *Journal of Cranio-Maxillo-Facial Surgery* 41 (2013) 270e273.
- 5. Colbert S *et al.* (2012), Squamous cell carcinoma arising in dentigerous cysts. *J CraniomaxillofacSurg*, 2012.

- 6. Correll RW *et al.* (1980), Lingual cortical mandibular defects: a radiographic incidence study. Oral Surg Oral Med Oral Pathol. 1980;50:287–291.
- 7. Ertas ET *et al.* (2015), Investigation and differential diagnosis of Stafne bone cavities with cone beam computed tomography and magnetic resonance imaging: Report of two cases. *J Oral MaxillofacRadiol* 2015;3:92-96.
- Herranz-Aparicio J *et al.* (2014), Stafne's bone cavity: An unusual case with involvement of the buccal and lingual mandibular plates. J ClinExp Dent. 2014;6(1):e96-9.
- 9. Jie He *et al.* (2019), Diagnosis and management of Stafne bone cavity with emphasis on unusual contents and location, *Journal of Dental Sciences* (2019) 14, 435e439.
- 10. Krafft T *et al.* (2010), A Stafne bone defect in the anterior mandible a diagnostic dilemma. Quintessence Int 2010;41:391-3.
- 11. MuraliGopika MG *et al.* (2016), Stafne cyst: Report of two unusual cases with review. *J Indian Acad Oral Med Radiol* 2016;28:314-316.
- Oikarinen VJ *et al.* (1974), An orthopantomographic study of developmental mandibular bone defects (Stafne's idiopathic bone cavities) *Int J Oral Surg.* 1974;3:71–76.
- 13. Pirklbauer K *et al.*(2012), Manifestation of an ameloblastic carcinoma ten years after follicular cyst enucleation in the mandibular ramus. *J CraniomaxillofacSurg* 40(4): 362e365, 2012.
- 14. Richard EL *et al.* (1957), Aberrant salivary gland tissue in mandible. Oral Surg 10:1086e1090, 1957.
- 15. Shibata H *et al.* (1991), Developmental lingual bone defect of the mandible. Report of a case. *Int J Oral MaxillofacSurg* 20(6): 328e329, 1991.
- 16. Shokri A *et al.* (2015), Is cone-beam computed tomography diagnostic for anterior Stafne bone cyst: Report of a rare case. Dent Hypotheses 2015;6:31-3.
- 17. Sisman Y *et al.* (2010), Anterior Stafne bone defect mimicking a residual cyst: A case report. Dentomaxillofac Radiol 2010; 39:124-6.
- 18. Stafne EC. (1942), Bone cavities situated near the angle of the mandible. *J Am Dent Assoc* 1942;29:1969e72.
- 19. Turkoglu K *et al.* (2010), Orhan K. Stafne bone cavity in the anterior mandible. *J CraniofacSurg* 2010; 21:1769-75.

How to cite this article:

Dwarkadas G Adwani *et al* (2020) 'Surgical Management of Stafney Bone Defect – A Case Report', *International Journal of Current Advanced Research*, 09(12), pp. 23530-23532. DOI: http://dx.doi.org/10.24327/ijcar.2020. 23532.4661
