International Journal of Current Advanced Research

ISSN: O: 2319-6475, ISSN: P: 2319-6505, Impact Factor: 6.614

Available Online at www.journalijcar.org

Volume 9; Issue 06(B); June 2020; Page No.22492-22493 DOI: http://dx.doi.org/10.24327/ijcar.2020.22493.4438



Research Article

UNRUPTURED TUBAL PREGNANCY- A CASE REPORT

¹Jay Tewari, ²Tahsin Munsif and ²Vineeta Tewari*

¹MBBS 1st Year Student, Kgmu, Lucknow ²Professor Department of Anatomy Era University Lucknow

ARTICLE INFO

Article History:

Received 4th Mrach, 2020 Received in revised form 25th April, 2020 Accepted 18th May, 2020 Published online 28th June, 2020

Key words:

Amenorrhoea, fallopian tube, ectopic pregnancy.

ABSTRACT

A 24 years old female with history of one & half month amenorrhoea presented with slight vaginal bleeding for 2 days. The finding of lower abdominal ultrasound was suggestive of right tubal pregnancy. On laparotomy, there was cystic mass on right adenexa near the fimbriated end of fallopian tube. The mass was clamped, cut &ligated saving the uterine tube. No postoperative complications were observed. The present case signifies the importance of ultrasound for early diagnosis of ectopic pregnancy.

Copyright©2020 **Jay Tewari, Tahsin Munsif and Vineeta Tewari.** This is an open access article distributed under the Creative Commons Attribution License, which permits unrestricted use, distribution, and reproduction in any medium, provided the original work is properly cited.

INTRODUCTION

A pregnancy that is not in the usual place within the uterus but is located in the Fallopian tube is tubal pregnancy. Tubal pregnancies are due to the inability of the fertilized egg to make its way through the Fallopian tube into the uterus. Previous pelvic inflammation damages the tubal epithelium and may predispose to delay in tubal transport .Any alteration in the normal tubal transport mechanisms can probably lead to ectopic pregnancy. Nidation of the embryo as an ectopic pregnancy most frequently occurs in the wider ampullary portion of the uterine tube, but may also occur in the narrow intramural portion or even in the ovary itself⁴.

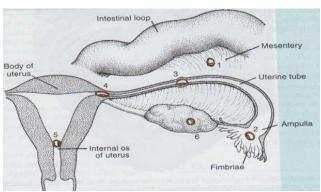

*Corresponding author: Vineeta Tewari
Professor Department of Anatomy Era University Lucknow

The Abnormal implantation sites:² are

- 1. Implantation in the abdominal cavity.
- 2. Implantation in the ampullary region of uterine tube.
- 3. Tubal implantation.
- 4. Interstitial implantation.
- 5. Implantation in the region of internal os.
- 6. Ovarian implantation.

Most ectopic pregnancies are anembryonic, although the continuing growth of trophoblast will produce a positive pregnancy test, and may cause rupture of uterine tube and significant intraperitoneal haemorrhage. Ectopic pregnancy with live embryo is the most dangerous because they grow rapidly and may be detected only when they have eroded the uterine tube wall and surrounding blood vessels as early as 8 weeks of gestation. Cornual ectopics may present with catastrophic haemorrhage because of rich blood supply in the surrounding muscularis. Ectopic pregnancy is a potentially fatal emergency condition if early diagnosis is missed^{3,4}.

Case Report

A 24 year old female came to the hospital with history of one and a half month amenorrhoea with slight vaginal bleeding for 2 days. Theurine pregnancy test was positive. The abdominal ultrasound showed a cystic structure approximately 2 mm in size the right adenexa with fetal pole like structure in it, measuring approximately 7 weeks + one day .Fetal cardiac activity was seen. In addition, no intrauterine gestational sac was visualized. Ectopic tubal pregnancy was suspected. There

were no significant past medical, surgical or gynaecological problems.

On examination patient appeared comfortable. Her blood pressure was 120/80 mmHg with a pulse rate of 80/min. There was no pallor, no cyanosis , chest was clear, temperature 37.2°C, and oxygen saturation of 99% on room air. Abdominal examination revealed no tenderness over the lower abdomen. Haemoglobin count was 12.4x 10 g/L and total white cell count was 7.0 x 10 g/L.A quantitative human chorionic gonadotropin (hCG) test was 24000 IU/L. She denied syncope, dyspnea, nausea, or vomiting and did not have a history of pelvic inflammatory diseases or sexually transmitted diseases (STDs).

She was admitted to the hospital. Patient was explained for laparotomy, high risk consent was taken. On laparotomy, there was cystic mass on right adenexa near the fimbriated end of fallopian tube. The mass was clamped, cut &ligated saving the uterine tube. Haemostasis was maintained.

The diagnosis of right tubal pregnancy was confirmed. Serum hCG level declined sharply afterwards and the patient discharged without incidence 5 days later.

DISCUSSION

Ectopic pregnancy is a emergency condition. It occurs in approximately 1% to 2% of all pregnancies, and >98% implant in the fallopian tube⁵. The incidence of ectopic pregnancies has been on rise. This is mainly due to increase in the incidence of pelvic inflammatory disease. Other contributing factors include advanced maternal age, assisted reproductive techniques, tubal surgery, congenital anomalies, intra-uterine device⁶. Most tubal pregnancies occur in women 35 to 44 years of age. The concept us may be arrested at any point during its migration through the uterine tube and implant in its wall¹. It is proposed that the occurrence of multiple ovulation spontaneously or by ovulation induction there is increased the risk of ectopic pregnancy⁷. The rhythmic endometrial wavelike movements in healthy normal cycling women responsible for ectopic implantation⁸. The alteration of the circular muscular activity of fallopian tubes due to the abnormal progesterone concentration can result in migration of correctly placed intrauterine fertilized ovum possibly into fallopian tube⁹.

Treatment of an ectopic pregnancy depends on its clinical presentation, size and β-hCG levels. A close inspection of the abdomen and pelvis must always be done when performing surgery for an ectopic gestation, especially the contralateral fallopian tube. In several cases, the contralateral pregnancy was found days to weeks after the initial surgery 10 .Surgical management is done in acute ruptured ectopic pregnancy, in haemodynamically unstable patient or in those who have failed medical treatment or have contraindications to medical treatment. Laparoscopi is the preferred treatment as it is associated with lower cost, less operating time, shorter hospital stays and faster recovery. Salpingectomy is the recommended treatment; however, salpingostomy can be considered for women with one tube who are wishing to preserve their fertility¹¹ .The present case signifies the importance of early ultrasound for diagnosing ectopic pregnancy even in low-risk

Conflicts of Interest

There are no conflicts of interest.

References

- 1. Susan Stranding .The Anatomical Basis of Clinical Practice, 41st Edition2016, Pg. 168.
- T W Saddler, Langman's Medical Embryology, 13th Edition 2016, Pg 54
- 3. Murray H, Baakdah H, Bardell T, Tulandi T. Diagnosis and treatment of ectopic pregnancy. CMAJ. 2005 Oct 11;173((8)):905–12.
- 4. Tay JI, Moore J. Ectopic pregnancy. BMJ. 2000 Apr 1;320((7239)):916–9.
- Xu, Hong.A spontaneous bilateral tubal pregnancy- A case report Medicine: September 2018, Volume 97 -Issue 38 - p12365.
- 6. Saxena P ,Laul P, Chaudhary G, Kadam VK. A rare case of ruptured twin tubal ectopic pregnancy. Fertil Sci Res [serial online] 2018;5:65-7.
- 7. Ayano F, Atsushi F, Rie F, *et al.* A case of bilateral tubal pregnancy. Gynecol Minim Invasive Therapy 2017;6:191–2.
- 8. Ijland MM, Evers JL, Dunselman GA, *et al.* Endometrial wavelike movements during the menstrual cycle. FertilSteril1996;65:746–9
- 9. Marion LL, Meeks GR. Ectopic pregnancy: history, incidence, epidemiology and risk factors. Clin Obstet Gynecol2012;55:376–86.
- 10. Sherman SJ, Wemer M, Husai M. Bilateral ectopic gestations. Int J GynaecolObstet1991;35:255–7.
- 11. Tam T, Khazaei A. Spontaneous unilateral dizygotic twin tubal pregnancy. J Clin Ultrasound 2009;37:104-6.

How to cite this article:

Jay Tewari, Tahsin Munsif and Vineeta Tewari (2020) 'Unruptured Tubal Pregnancy- A Case Report', *International Journal of Current Advanced Research*, 09(06), pp. 22492-22493. DOI: http://dx.doi.org/10.24327/ijcar.2020.22493.4438
